

Rare Malformation Syndromes: Diagnosis and Management

Cristina-Crenguța Albu¹, Dinu-Florin Albu², and Ștefan-Dimitrie Albu¹ ¹ "Carol Davila" University of Medicine and Pharmacy, Bucharest, Romania ² "Panait Sîrbu" Hospital, Bucharest, Romania Corresponding Author: Cristina-Crenguța Albu

Submitted: 01-11-2022	Accepted: 12-11-2022

ABSTRACT: Birth defects have a major impact on neonatal, infant, and childhood mortality and morbidity. According to World Health Organization, about 240 000 newborns die worldwide within 28 days of birth every year due to birth defects. Also, birth defects cause a further 170 000 deaths of children between the ages of 1 month and 5 years. The main causes of birth defects are genetics, chromosomal abnormalities or single gene defects, exposures to medicines, chemicals, radiation, certain pollutants, maternal nutritional deficiencies or other toxic substances, environmental factors including infectionsduring pregnancy, and unknown causes.

The spectrum of severe birth defects may vary over time or with geographical area, reflecting the interaction between genetic and non-genetic factors. The focus of this study is to present our experience in the early prenatal diagnosis and management of rare malformation syndromes.

KEYWORDS:Down syndrome, Ebsteinanomaly, Chromosomal duplication.

I. INTRODUCTION

Congenital anomalies have a significant impact on neonatal, infant, and childhood mortality and morbidity. [1]

According to World Health Organization, about 240 000 newborns die worldwide within 28 days of birth every year due to birth defects. [2] Also, birth defects cause a further 170 000 deaths of children between the ages of 1 month and 5 years. [2]

The most common types of major congenital malformations are heart defects, neural tube defects, and Down syndrome. [1, 3]

The main causes of birth defects are genetics, chromosomal abnormalities or single gene defects, exposures to medicines (alcohol, phenytoin), chemicals, radiation, certain pollutants, maternal nutritional deficiencies (folate deficiency) or other toxic substances, environmental factors including infections during pregnancy (syphilis, rubella), and unknown causes. [4-7]

The spectrum and prevalence of severe birth defects may vary over time or with geographical area, reflecting the interaction between genetic and non-genetic factors. [1, 8-11]

The focus of this study is to present our experience in the early prenatal diagnosis and management of rare malformation syndromes.

II. DOWN SYNDROME ASSOCIATED WITH EBSTEIN ANOMALY

Ebstein anomaly is a rare congenital abnormality involving the tricuspid valve and the right ventricle.[12]

Down syndrome is associated with congenital cardiac malformations in almost 40-50% of the cases. [13]

The most common congenital heart malformations associated with Down syndrome are atrioventricular septal defects, ventricular septal defects, atrial septal defects, patent ductusarteriosus, and tetralogy of Fallot. [3, 14]

We present a rare case of Down syndrome associated withEbstein anomaly, diagnosed prenatally in a 25 weeks fetus.

The ultrasound examination, performed transabdominally, using a General Electric ultrasound machine, revealed the presence of a monofetal pregnancy, in evolution, with the fetus in a cephalic presentation.

Ultrasound examination of the viscerocranium indicated: cerebral ventriculomegaly, with the posterior horns of the cerebral ventricles 10.5 mm, compared to 6 mm, which is the normal value corresponding to intrauterine development (Fig. 1).

Ultrasound morphological examination of the fetal thorax indicated the following cardiac anomalies: increased fetal heart circumference (106 mm), enlarged right atrium, tricuspid valve



displaced apically, and normal interventricular septum (Fig. 2).

Also, pleural effusion was detected.

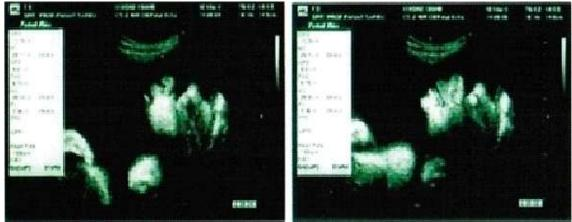

Figure 1.Ultrasound examination of the fetal head using two-dimensional ultrasound (2D) showing fetal facial profile

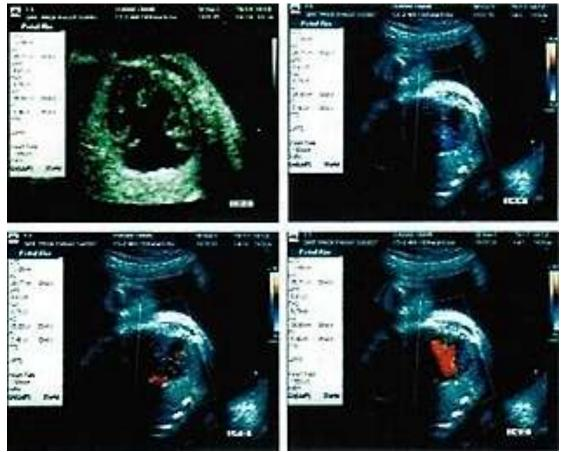

Figure 2.Ultrasound examination of the fetalcord using two-dimensional ultrasound (2D) and 2D power Doppler



Considering the congenital malformations highlighted at the ultrasound scan, further prenatal investigations were recommended.

The results of non-invasive and invasive prenatal investigations, as well as the results of the cytogenetic examinations, confirmed the diagnosis of Down syndrome associated withEbstein anomaly, in a 25 weeks male fetus.

Amniocentesis and the analysis of fetal chromosomes revealed the presence of an abnormal fetal karyotype, respectively 47,XY,+21 (Fig. 3).

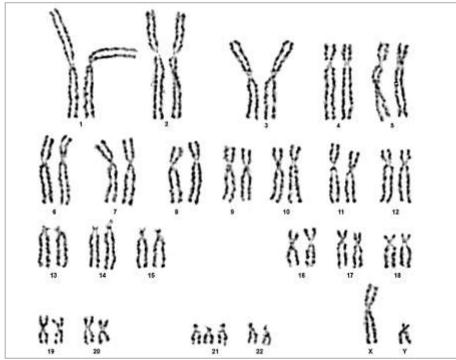

Figure 3.Fetal karyotype: 47,XY,+21

III. CHROMOSOMAL DUPLICATION: DUP(1)(Q32Q44)

Duplications of the long arm of chromosome 1 are rare and mostly the result of abnormal segregation of parental translocation chromosomes and their homologues. [15-19]

A 39-year-old Caucasian patient, pregnant for the first time, with no significant personal or family medical history, came to our clinic for a fetal morphology ultrasound examination.

Detailed ultrasound examinationrevealed a series of fetal anomalies were found, including cerebral ventriculomegaly and choroid plexus cysts (Fig. 4).

Considering the congenital malformations highlighted at the ultrasound scan, amniocentesis and the analysis of fetal karyotype were recommended.

The karyotype analysis of amniotic fluid cells detected fetal structural chromosomal changes,

respectively chromosomal duplication, dup(1)(q32q44), and fetal karyotype 46,XY,dup(1)(q32q44).

The parental karyotype performed from peripheral blood did not register the presence of parental chromosomal abnormalities.

The child was born at 39 weeks and was underweight, with a weight of 2.350 grams, a body length of 45 cm, and a body circumference of 34.3 cm.

The newborn presented facial dysmorphia:

- receding forehead;
- rounded and weakly lobed ears;
- hypertelorism;

- oblique palpebral slits, directed upwards and backwards;

ogival palate.

It was also noted that the soles of the feet were longer, with the second and trird toes shorter.



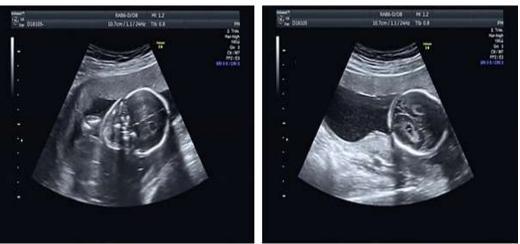

Figure 4. Ultrasound examination of the fetal head using two-dimensional ultrasound

The CT scan of the cephalic extremity indicated the prominence of the posterior horns of the lateral cerebral ventricles, and the X-ray examination of the skeleton indicated the presence of 11 pairs of ribs.

Sonographic evaluation of the abdomen revealed the presence of left renal hydronephrosis.

This is one of the very few cases of duplication dup(1)(q32q44) reported in the specialized literature.

IV. CONCLUSION

Global progress in reducing child mortality worldwide is remarkable, with significant declines in the mortality rate of children up to preschool age.

As a result, we believe that any isolated congenital defect must be thoroughly investigated, prenatal genetic investigations being crucial, for early diagnosis and effective case management to improve children's quality of life.

Compliance with ethical standards Acknowledgments

We gratefully acknowledge to all the patients for giving the necessary permission to report this research.

Disclosure of conflict of interest

The authors declare no conflict of interest.

Statement of informed consent

Informed consent was obtained from the patient included in the study.

Authors' contributions

Authors C.-C.A., D.-F.A. and Ş.-D.A. contributed to this work in conceptualization, methodology, software, and formal analysis.

Ş.-D.A. contributed in software, formal analysis, and data curation.

C.-C.A. and D.-F.A. contributed in validation, supervision, project administration.

All authors have read and agreed to the published version of the manuscript.

Funding

No funding was received for this study.

REFERENCES

- [1]. Albu CC, VasilacheA, TanaseM, StanciuIA, Albu DF, AlbuSD. The power of noninvasive prenatal diagnosis in the early detection of severe structural birth defects. World J Pharm Res. 2021;10(5):39-46. DOI: 10.20959/wjpr20215-20315
- [2]. Birth defects [Internet]. World Health Organization. World Health Organization; [cited 2022Oct29]. Available from: https://www.who.int/news-room/factsheets/detail/birth-defects
- [3]. Albu CC, Albu D, Albu S, Patrascu A, Musat A, Goganau AM. Early Prenatal Diagnosis of an Extremely Rare Association of Down Syndrome and Transposition of the Great Vessels. Rev. Chim., 2019; 70(7): 2574-2578. doi: 10.37358/RC.19.7.7383
- [4]. MecMadodaSambatha observes birth defects day, 3 mar [Internet]. South African Government. 2022 [cited 2022Oct29]. Available from:



https://www.gov.za/speeches/birth-defectsday-2-mar-2022-0000

- [5]. Albu, D.F., Onofriescu, M., Nada, E.S., Ion, G., Milicescu, S., Albu, S.D., Albu, C.C. (2021). The Importance of Customized Biometric Correlations in the Prevention of Growth and Development Disorders A Determining Factor in the Social Integration of Children and Adolescents with Mental Disabilities. Revista de CercetaresiInterventieSociala, 72, 324-337, DOI: 10.33788/rcis.72.20
- [6]. Albu CC, Albu DF, Pătraşcu A, Albu ŞD, Efrem IC, Gogănău AM. Prenatal diagnosis of syndromicalobarholoprosencephaly associated with digynictriploidyfetus. Rom J MorpholEmbryol. 2020 Oct-Dec;61(4):1309-1316. doi: 10.47162/RJME.61.4.32. PMID: 34171079; PMCID: PMC8343603.
- [7]. Nadă ES, Albu DF, Pătraşcu A, Albu ŞD, Gogănău AM, Albu CC. Current opportunities and new horizons into the genetic study of infertility. Rom J MorpholEmbryol. 2021 Jan-Mar;62(1):191-200. doi: 10.47162/RJME.62.1.18. PMID: 34609421; PMCID: PMC8597361.
- [8]. Blue GM, Kirk EP, Sholler GF, Harvey RP, Winlaw DS. Congenital heart disease: current knowledge about causes and inheritance. Med J Aust, 2012; 197(3): 155-9. DOI:10.5694/mja12.10811.
- [9]. Albu CC, Albu DF, Albu SD. The importance of first trimester ultrasound examination in the early diagnosis of a rare congenital malformation. European J. Biomed. Pharm. Sci. 2021;8(1):148-150. DOI:10.17605/OSF.IO/PES2Z
- [10]. Bencze MA, Imre M, Albu CC, Albu SD, Albu DF, Tancu AMC. Early non-invasive diagnosis of fetal anencephaly. European J. Biomed. Pharm. Sci. 2021;8(1):171-175. DOI: 10.17605/OSF.IO/3GDJA
- [11]. Albu C, Albu DF, Albu SD. The potential of prenatal diagnosis in the early detection of congenital malformations. Int J Med Res Rev. 2021;9(1):54-57. DOI: 10.17511/ijmrr.2021.i01.08 Available from: https://ijmrr.medresearch.in/index.php/ijmrr/ article/view/1233
- [12]. Singh DP, Hussain K, Mahajan K. Ebstein Anomaly And Malformation. [Updated 2022 Jun 6]. In: StatPearls [Internet]. Treasure Island (FL): StatPearls Publishing; 2022

Jan. Available from: https://www.ncbi.nlm.nih.gov/books/NBK53 4824/

- [13]. Rowe RD, Uchida IA. Cardiac malformation in mongolism: a prospective study of 184 mongoloid children. Am J Med. 1961 Nov;31:726-35. doi: 10.1016/0002-9343(61)90157-7. PMID: 14494652.
- [14]. Siehr SL, Punn R, Priest JR, Lowenthal A. Ebstein anomaly and Trisomy 21: A rare association. Ann PediatrCardiol. 2014 Jan;7(1):67-9. doi: 10.4103/0974-2069.126569. PMID: 24701093; PMCID: PMC3959069.
- [15]. Morris ML, Baroneza JE, Teixeira P, Medina CT, Cordoba MS, Versiani BR, Roese LL, Freitas EL, Fonseca AC, Dos Santos MC, Pic-Taylor A, Rosenberg C, Oliveira SF, Ferrari I, Mazzeu JF. Partial 1q Duplications and Associated Phenotype. MolSyndromol. 2016 Feb;6(6):297-303. doi: 10.1159/000443599. Epub 2016 Feb 4. PMID: 27022331; PMCID: PMC4803000.
- [16]. Nowaczyk MJ, Bayani J, Freeman V, Watts J, Squire J, Xu J. De novo 1q32q44 duplication and distal 1q trisomy syndrome. Am J Med Genet A. 2003 Jul 15;120A(2):229-33. doi: 10.1002/ajmg.a.20028. PMID: 12833404.
- [17]. Bartsch C, Aslan M, Köhler J, Miny P, Horst J, Holzgreve W, Rehder H, Fritz B. Duplication dup(1)(q32q44) detected by comparative genomic hybridization (CGH): further delineation of trisomies 1q. FetalDiagnTher. 2001 Sep-Oct;16(5):265-73. doi: 10.1159/000053926. PMID: 11509847.
- [18]. Albu CC, Vasilache A, Stanciu IA, Suciu I, Teodorescu E, Dragomirescu AO, Albu SD, Nada ES, Albu DF, Ionescu E. De novo apparently balanced translocation with a novel abnormal phenotype: review and case presentation. Rom J Leg Med. 2021;29(2):196-204.DOI: 10.4323/rjlm.2021.196.
- [19]. Duba HC, Erdel M, Löffler J, et al. Detection of a de novo duplication of 1q32qter by fluorescence in situ hybridisation in a boy with multiple malformations: further delineation of the trisomy 1q syndrome. Journal of Medical Genetics. 1997 Apr;34(4):309-313. DOI: 10.1136/jmg.34.4.309. PMID: 9138155; PMCID: PMC1050918.